



PATIENT PRESENTING CLINICAL SIGNS

Violet Ballentine History: Lethargy, anorexia, constipation.

SPECIES Physical Examination: N/A.

Feline Urinalysis: N/A.

CBC: N/A.

BREED Serum Biochemistry: N/A.

DLH Radiographic Findings: N/A.

SEX ULTRASONOGRAPHIC EXAMINATION OF THE ABDOMEN

FS **Urinary System**

Age Full urinary bladder with a normal thickness and appearance of the wall. Large amount of floating hyperechogenic sediment present. No uroliths evident.

9 years

WEIGHT Normal trigone area, proximal urethra (0.2 cm) and iliac blood vessels.

14 # Normal iliac lymph nodes. Ureters not visualized.

Normal renal size (left 4.3 cm, right 4.2 cm), echogenic appearance, cortico-medullary differentiation, pelvis, and capsule.

INTERPRETED BY **Reproductive System**

Remo Lobetti, BVSc,
MMedVet (Med), PhD, Dipl.
ECVIM

Adrenal Glands

N/A.
Normal position, echogenic appearance, shape, and size. Left 0.36 cm, right 0.41 cm.

IMAGING PERFORMED BY **Spleen**

Sonya Myers, DVM

HOSPITAL NAME Normal size (0.7 cm) and echogenic appearance. Smooth homogenous parenchyma, regular curvilinear capsule, and normal vasculature. No inflammatory, neoplastic, infarction, or infiltrative changes evident.

Oviedo Veterinary Care and
Emergency

REFERRING VET **Liver**

Dr Chow Normal size, echogenic appearance, portal markings, and regular curvilinear capsule. No nodules or masses evident.

INVOICE **Gall bladder**

304095 Full containing normal anechoic bile. Normal thickness and echogenic appearance of the wall. Normal bile duct (0.2 cm).

DATE

4/8/23



PATIENT *Gastrointestinal*

Violet Ballentine Normal appearance of the stomach, duodenum, small intestine, and colon with no loss of layering, normal wall thickness (stomach 0.31 cm, duodenum 0.2 cm, jejunum 0.23 cm, colon 0.14 cm) and peristalsis, and no distension of the lumen.

SPECIES

Feline

Pancreas

BREED

DLH

Normal size (left 0.8 cm, right 0.8 cm) and echogenic appearance, Regular capsule. Normal echogenic appearance of the mesentery and fat surrounding the pancreas.

SEX

FS

Normal mesenteric lymph nodes (1.5 cm).
No ascites evident.

Age

9 years

ULTRASONOGRAPHIC FINDINGS

Primary Findings:

- None.

WEIGHT

14 #

Secondary Findings:

- Urinary bladder sediment.

INTERPRETED BY

Remo Lobetti, BVSc,
MMedVet (Med), PhD, Dipl.
ECVIM

INTERPRETATION OF THE FINDINGS & FURTHER RECOMMENDATIONS

In essence a normal ultrasound examination of the abdomen.

Further assessment that could be considered would be urinalysis and urine culture.

IMAGING PERFORMED BY

Sonya Myers, DVM

HOSPITAL NAME

Oviedo Veterinary Care and
Emergency

REFERRING VET

Dr Chow

INVOICE

304095

DATE

4/8/23



PATIENT

Violet Ballentine

SPECIES

Feline

BREED

DLH

SEX

FS

Age

9 years

WEIGHT

14 #

IMAGES

Urinary bladder



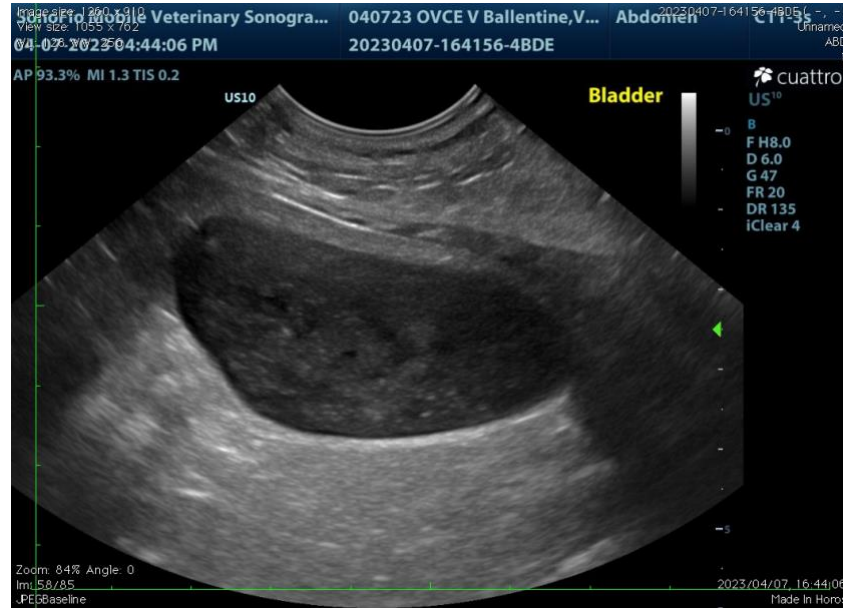

INTERPRETED BY

Remo Lobetti, BVSc,
 MMedVet (Med), PhD, Dipl. ECVIM

The information and recommendations provided are based on the images presented by the referring veterinarian. No evaluation can be communicated regarding pathology that was not visible in the image/video clips provided.

IMAGING PERFORMED BY

Sonya Myers, DVM

Thank you for this referral. If the clinical or image interpretation does not parallel your findings or if I can be of any further assistance, please contact me.

HOSPITAL NAME

Oviedo Veterinary Care and
 Emergency

Remo Lobetti, BVSc, MMedVet (Med), PhD, Dipl. ECVIM (Internal Medicine)
rlobetti@mweb.co.za

REFERRING VET

Dr Chow

INVOICE

304095

DATE

4/8/23